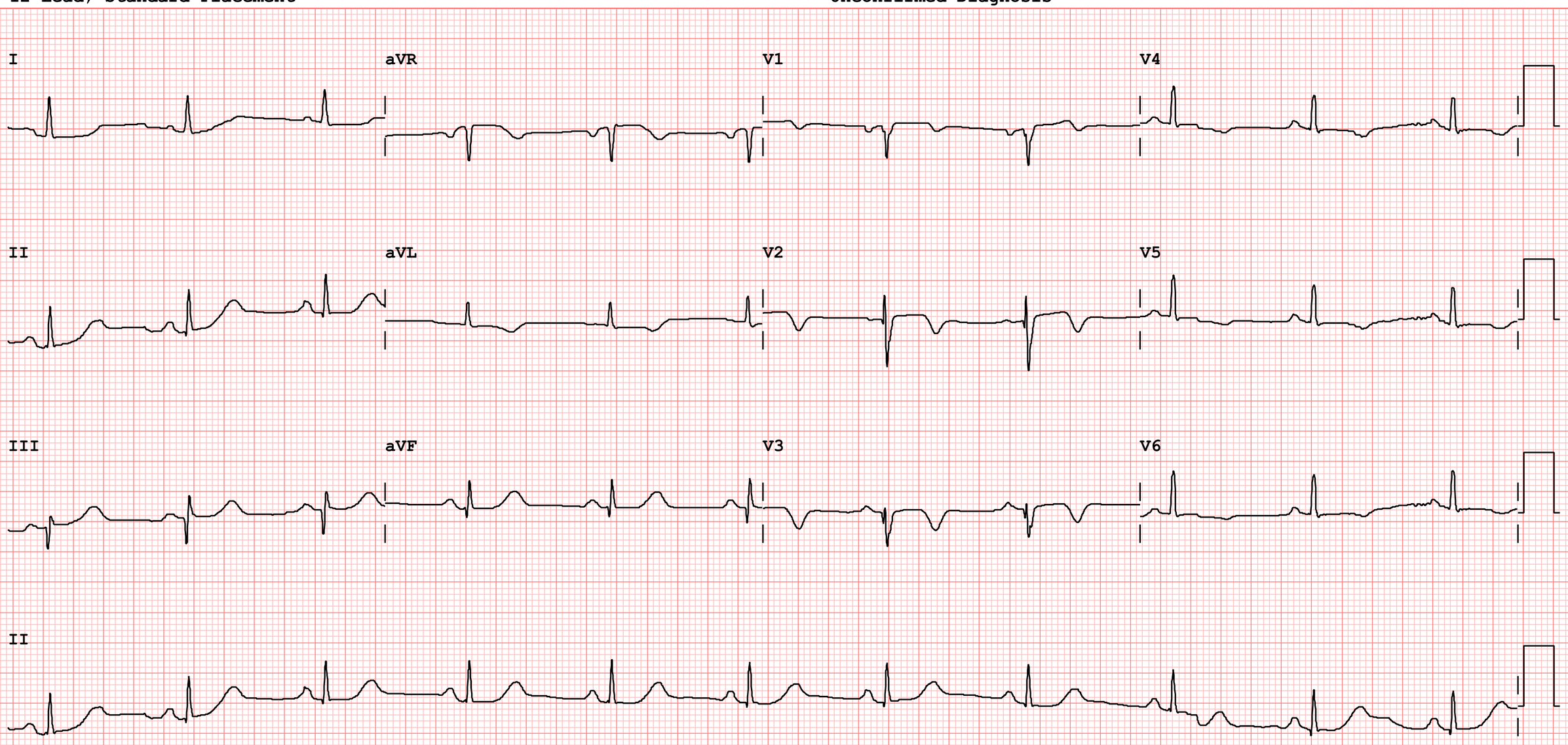
KOMMIDI SHANKAR REDDY 19/02/2022 10:44:03

63 Years Male SRINIVASA HEART CENTRE,HNK,WGL.

Rate	65	. SINUS RHYTHM	normal P axis, V-rate 50- 99
RR	923	. LEFT ATRIAL ENLARGEMENT	P, P'>60mS, <-0.15mV V1
PR	145	. INFERIOR INFARCT, OLD	Q >35mS, II III aVF
QRSD	90	. ABNRM T, CONSIDER ISCHEMIA, ANTEROLATERAL LDS	T <-0.20mV, I aVL V2-V6
QT	444	. BASELINE WANDER IN LEAD(S) II,aVF	
QTcB	462		
QTcF	456		
--AXIS--			
P	66		
QRS	30		
T	90		

- ABNORMAL ECG -

12 Lead; Standard Placement Unconfirmed Diagnosis



Device: Speed: 25 mm/sec Limb: 10 mm/mV Chest: 10.0 mm/mV F 60~ 0.15-150 Hz 100B CL P?